Fig. 1

Reference Coordinate System for FSU Translations & Rotations



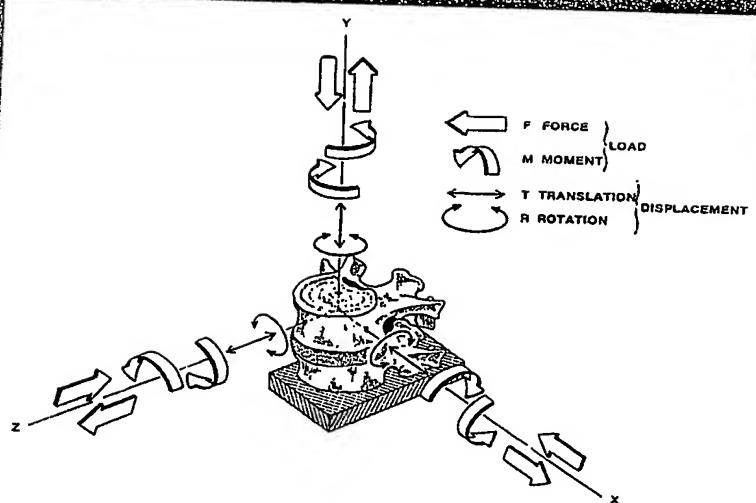

y-z: sagittal plane
x-z: transverse plane
x-y: frontal plane

Fig. 2
z axis: anterior-posterior direction
x axis: lateral-medial direction
y axis: cephalad-caudal direction

Figure 3

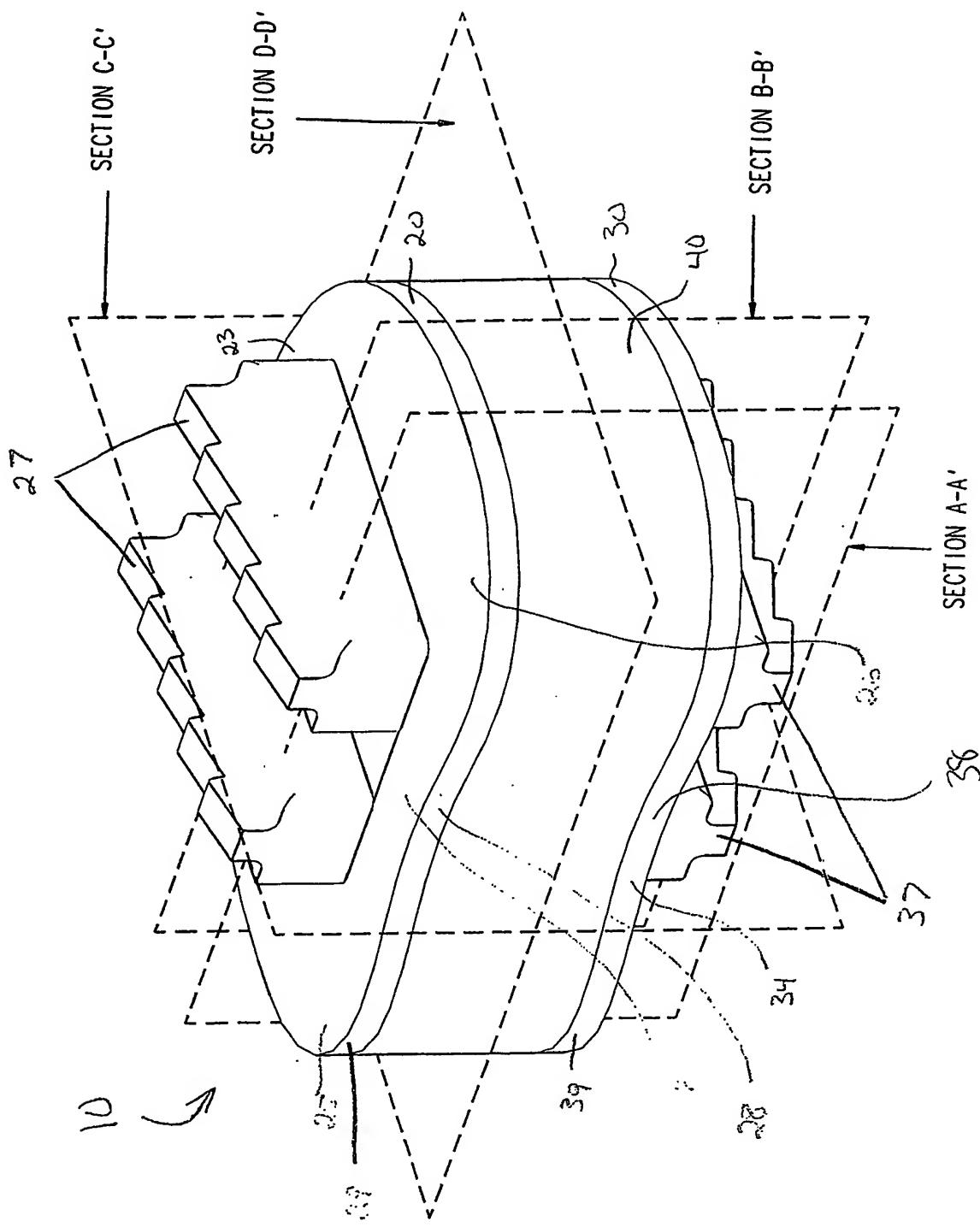

Figure 3a

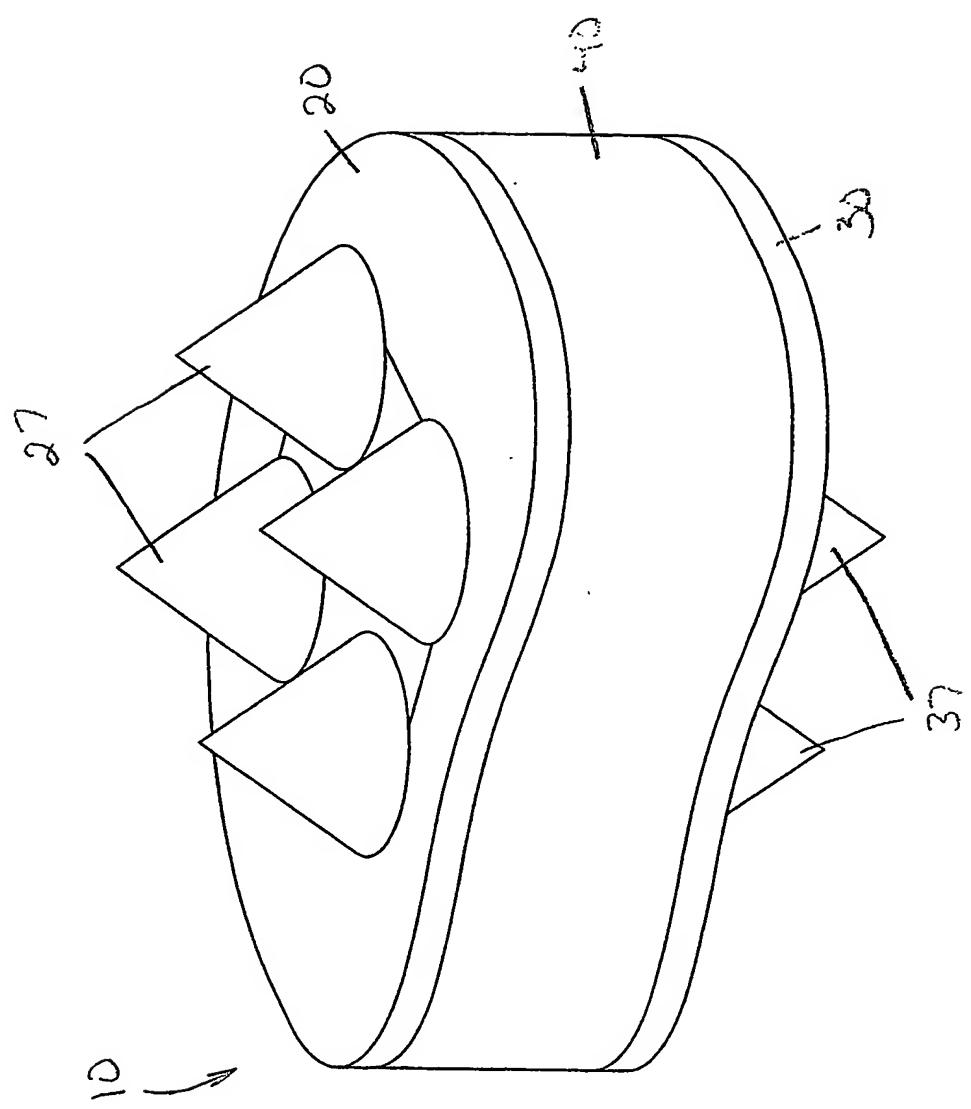

Figure 3b



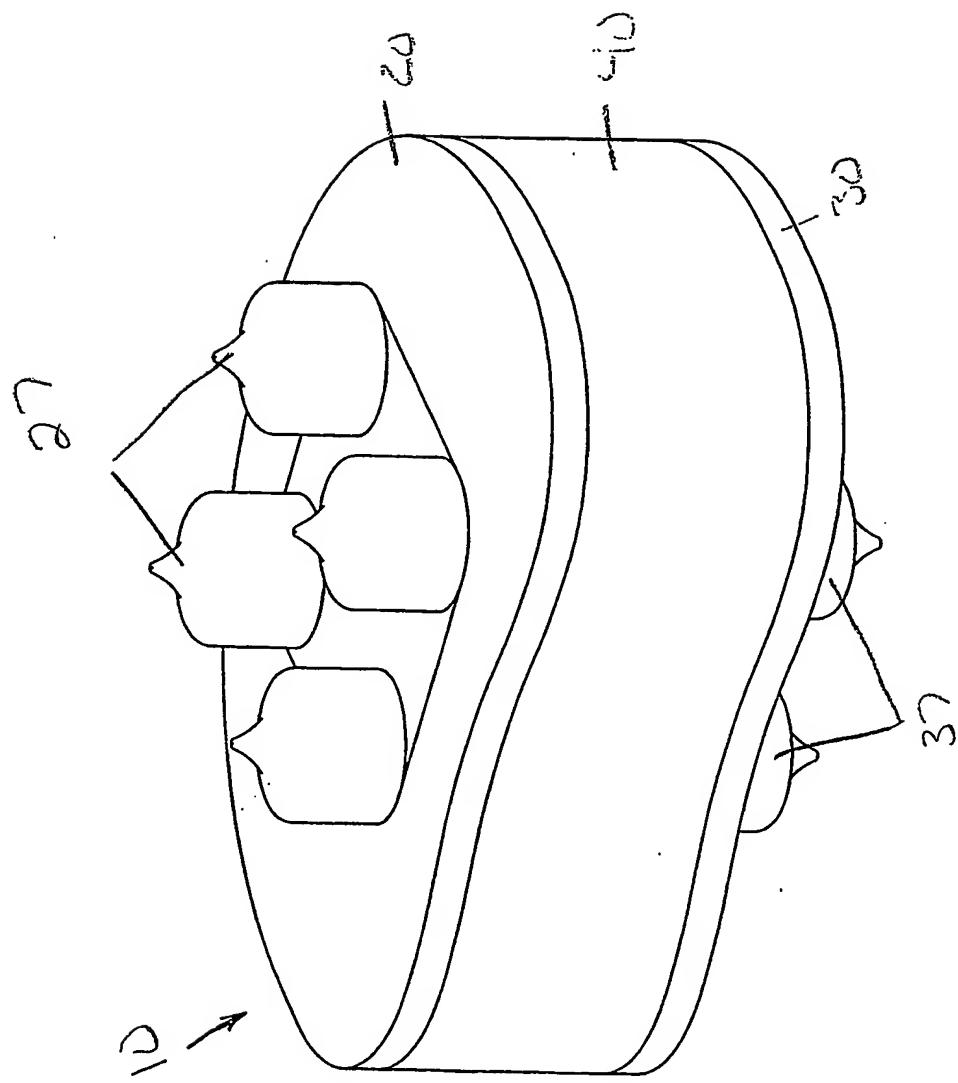

5/29

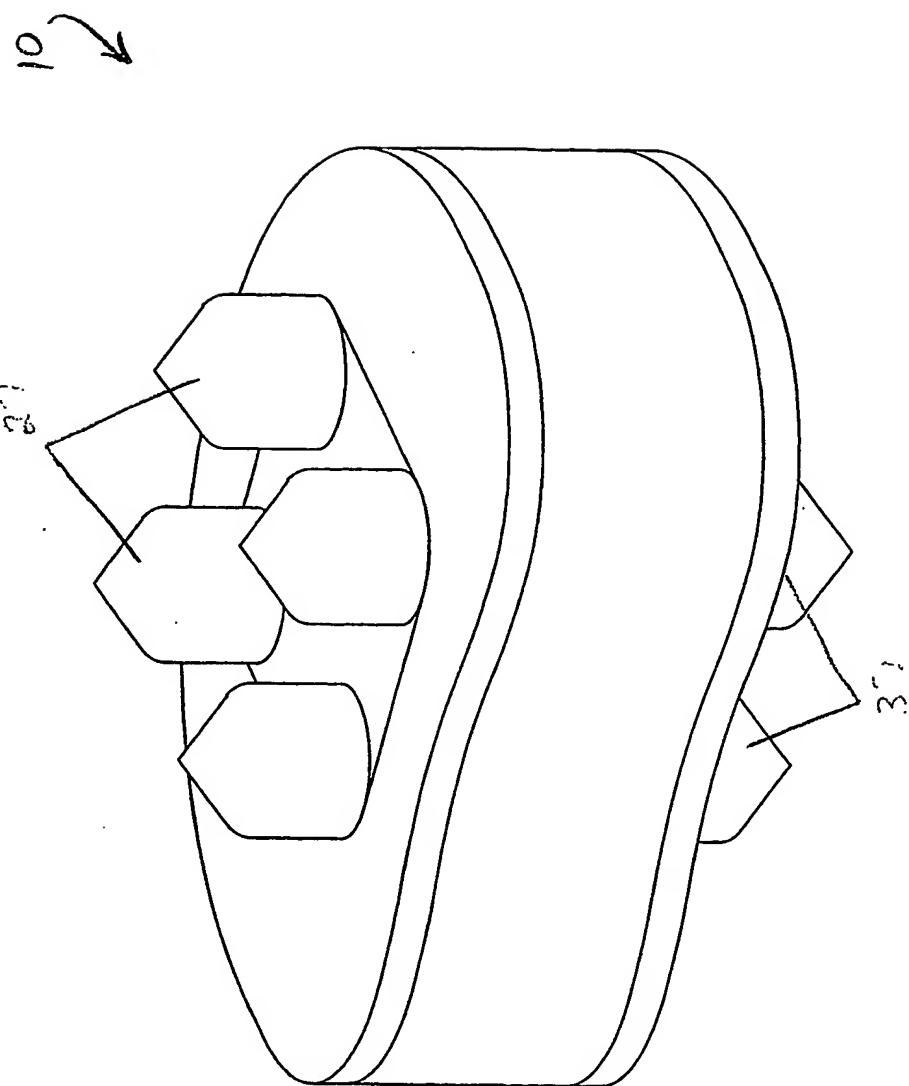

Figure 3c

6/29



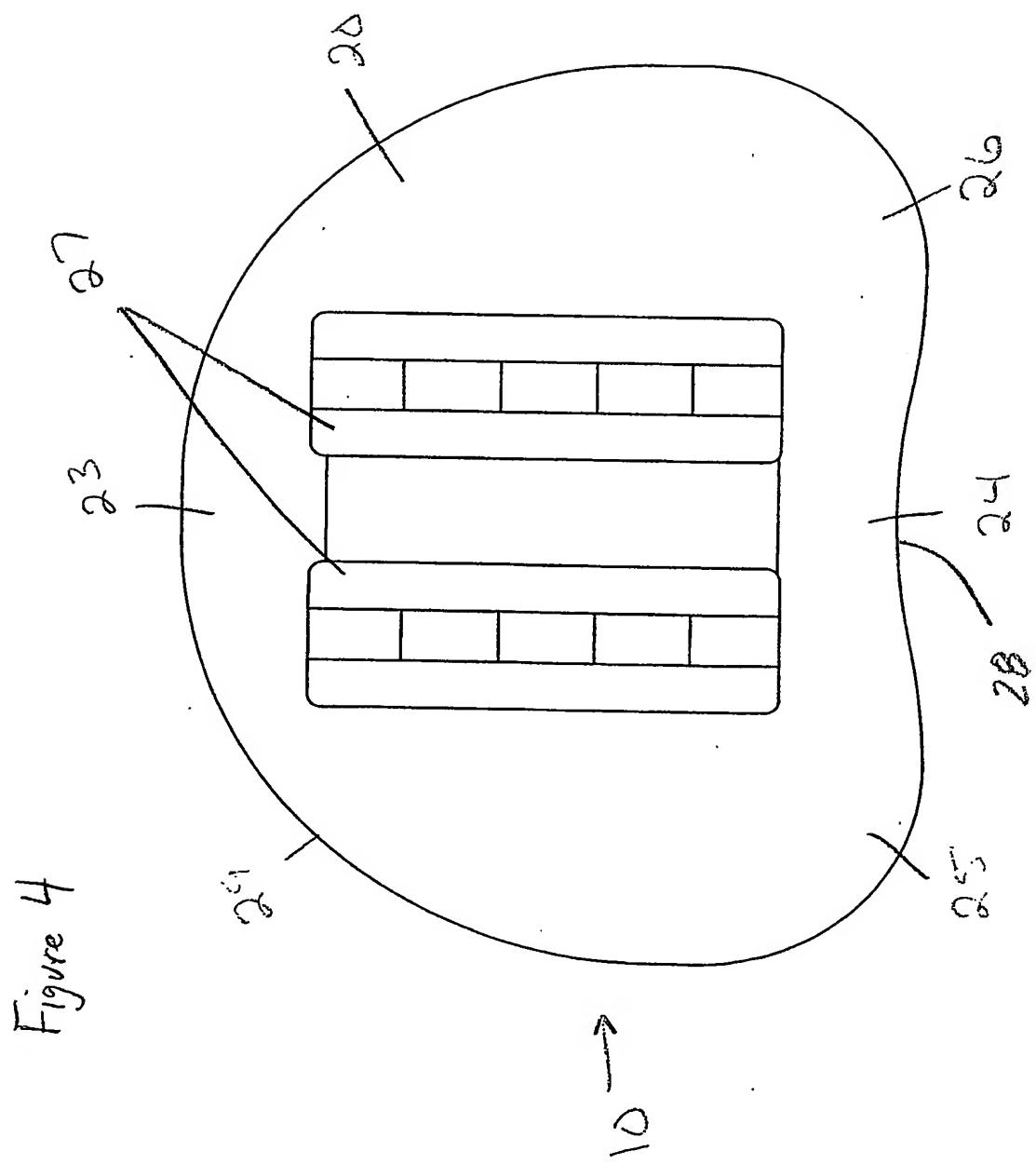

7/29

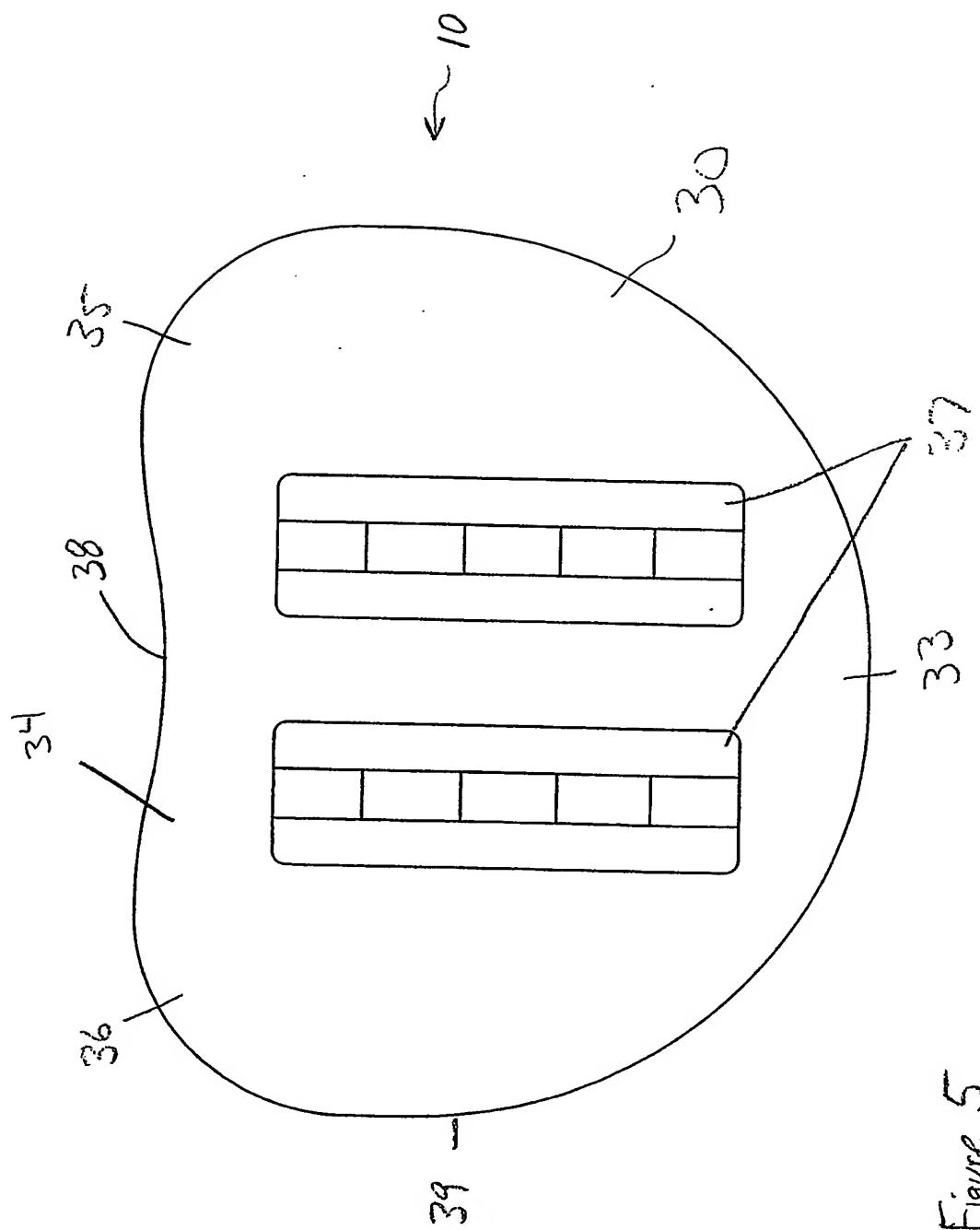

Figure 5

Figure 6

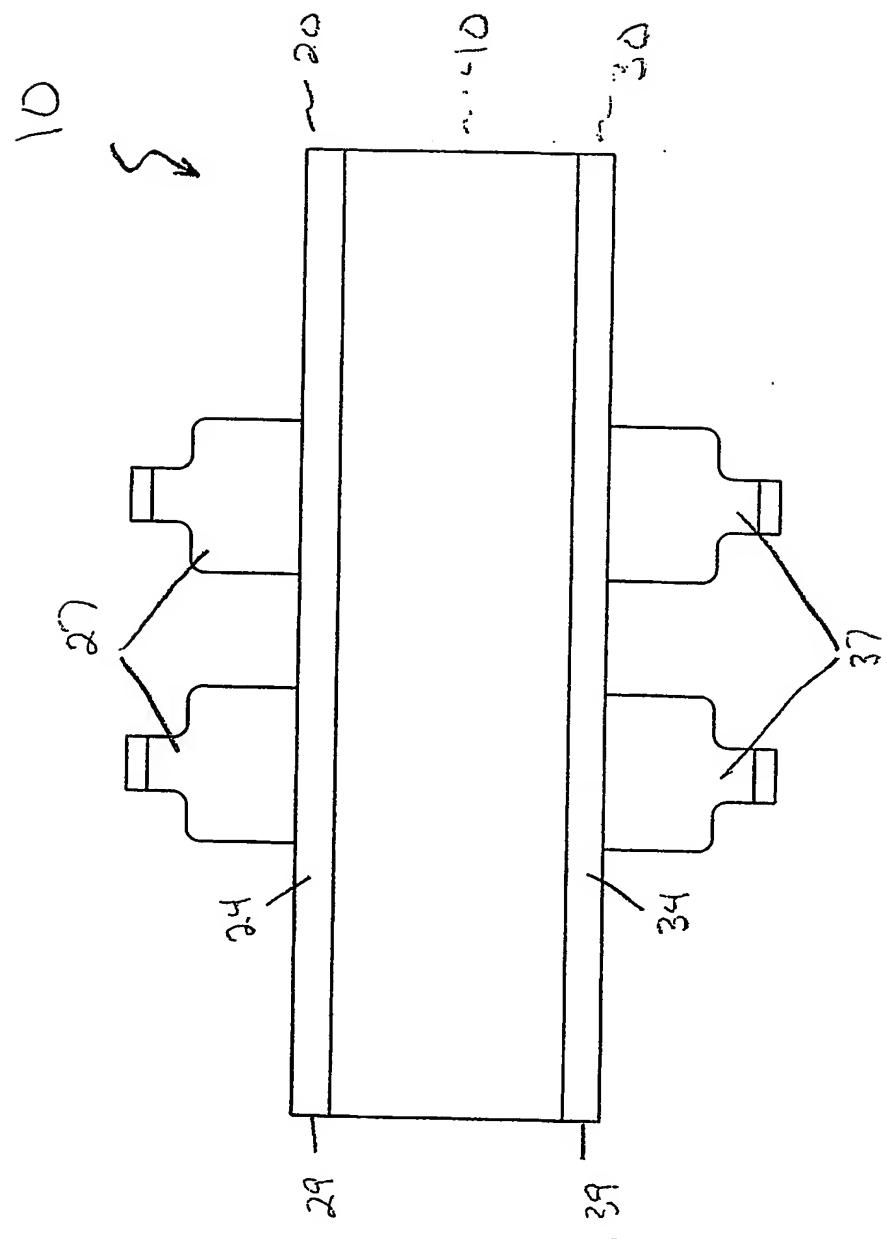

9/29

Figure 7.



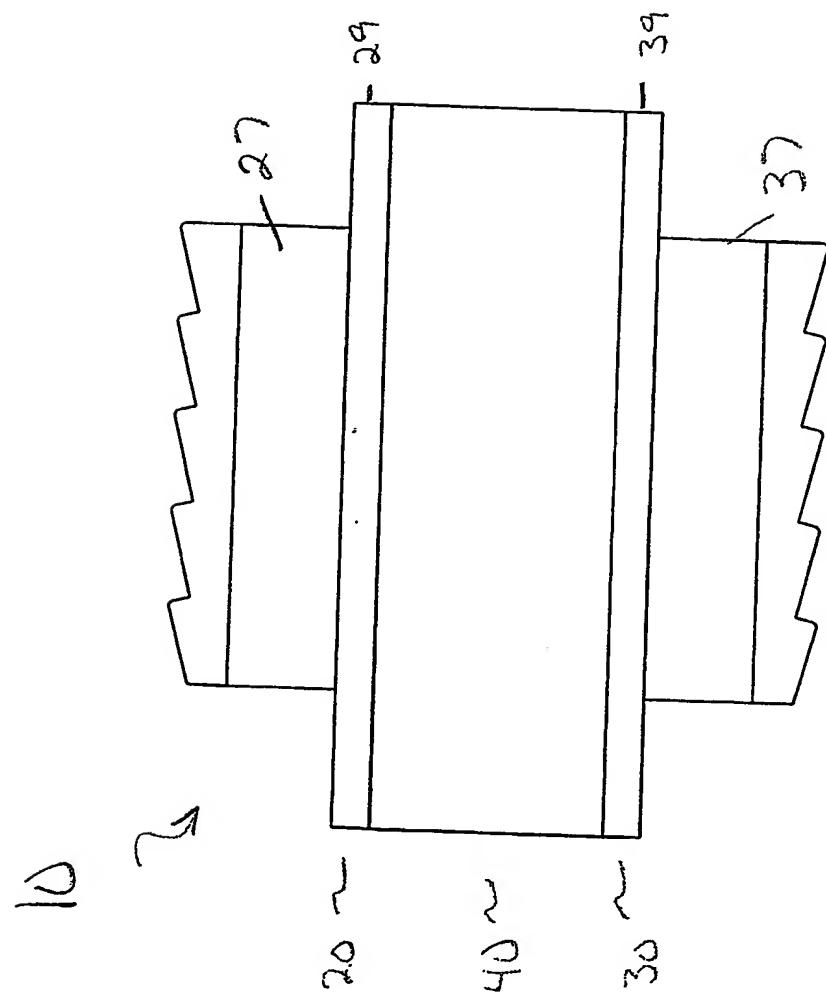

10/29



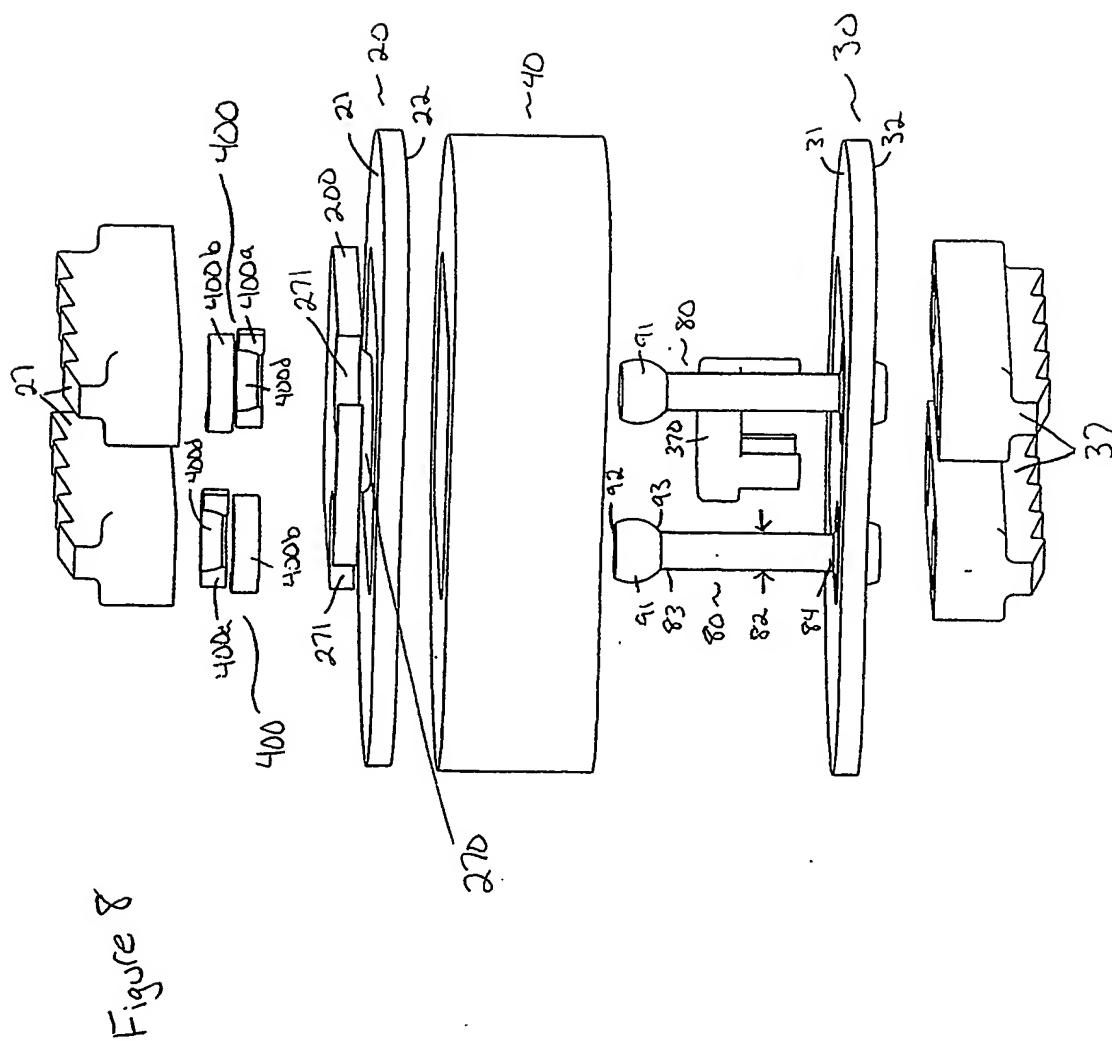

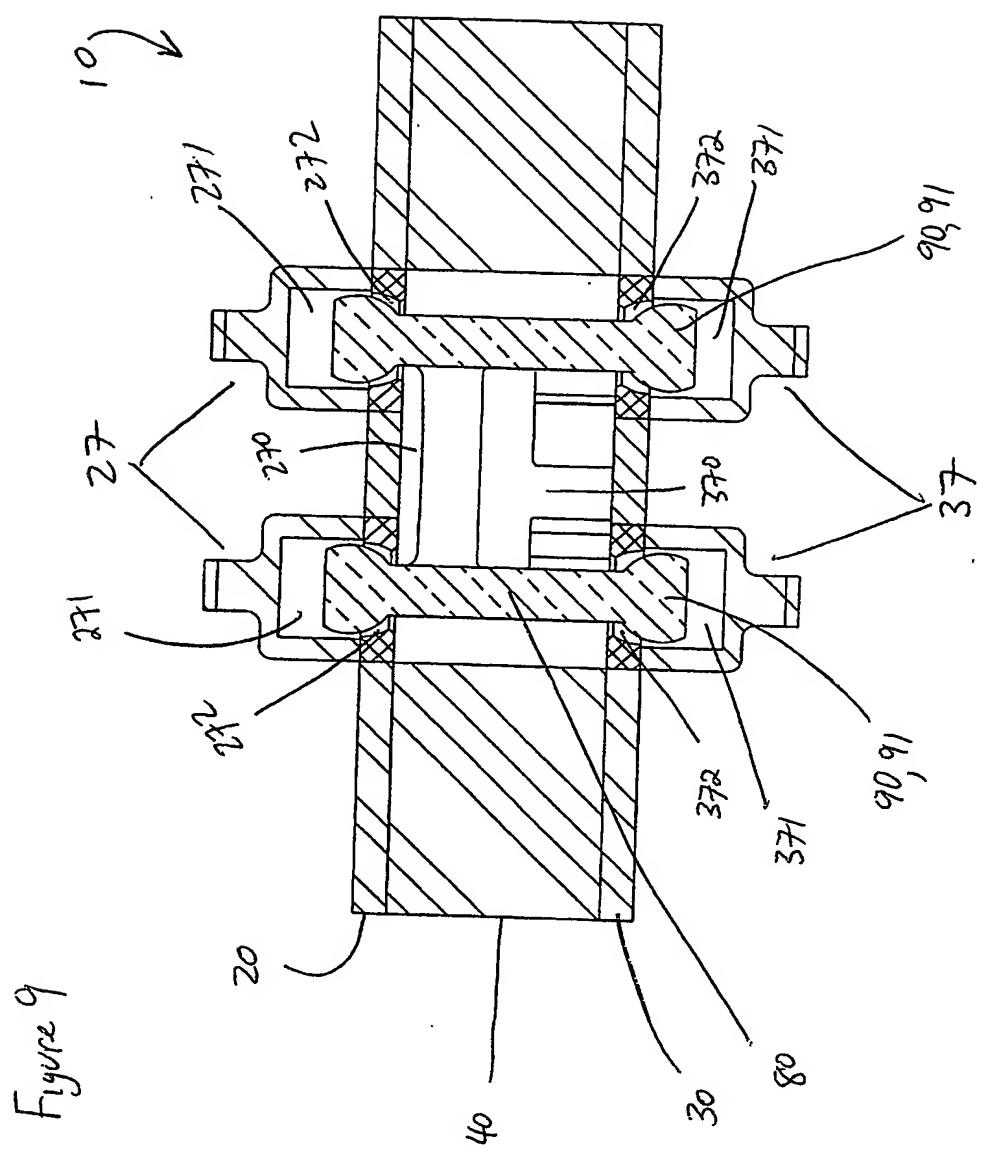

Figure 9

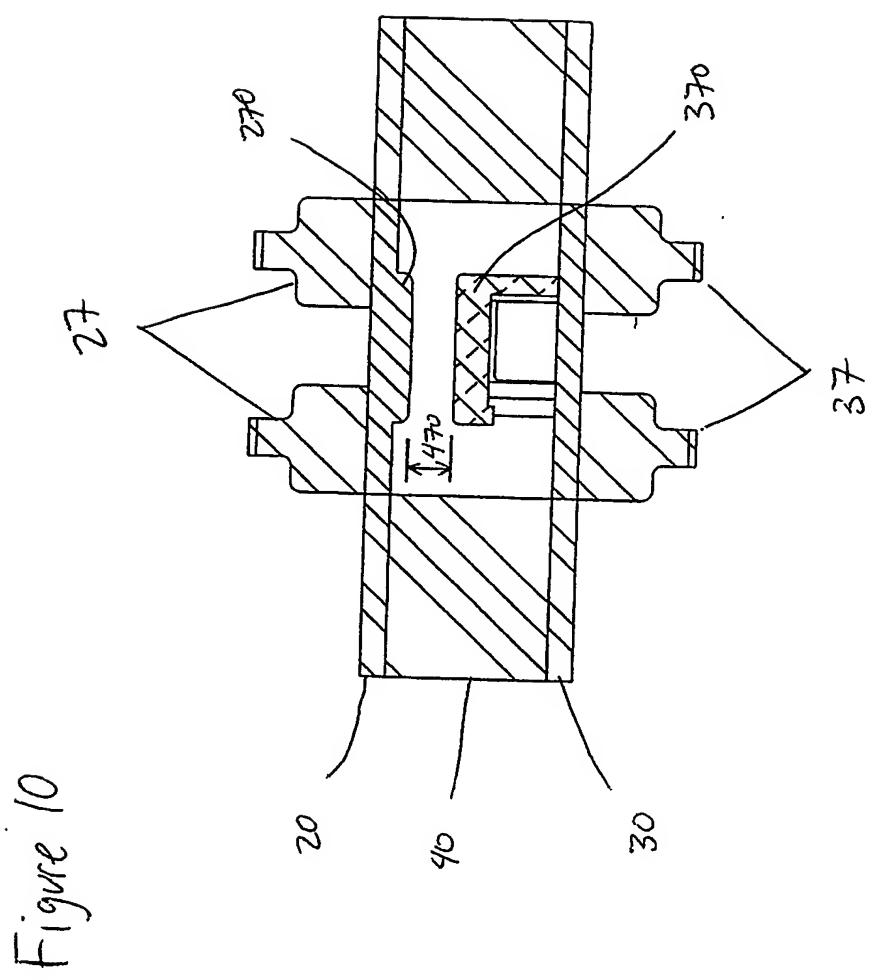

Figure 10



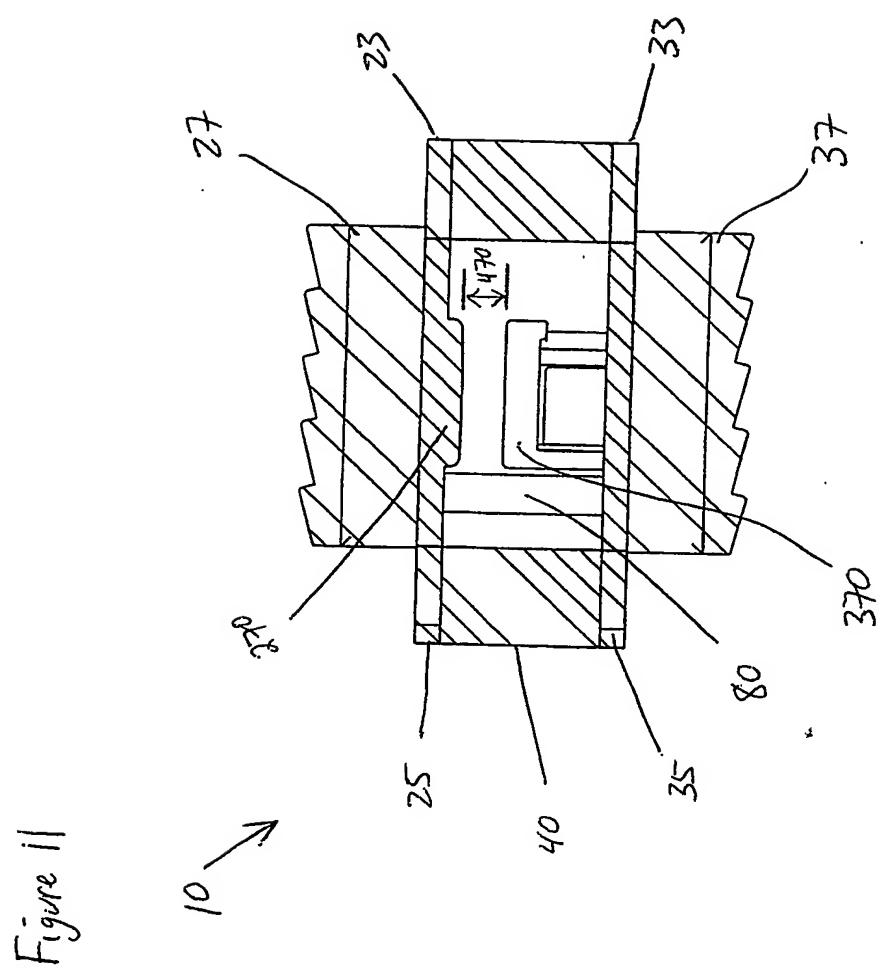

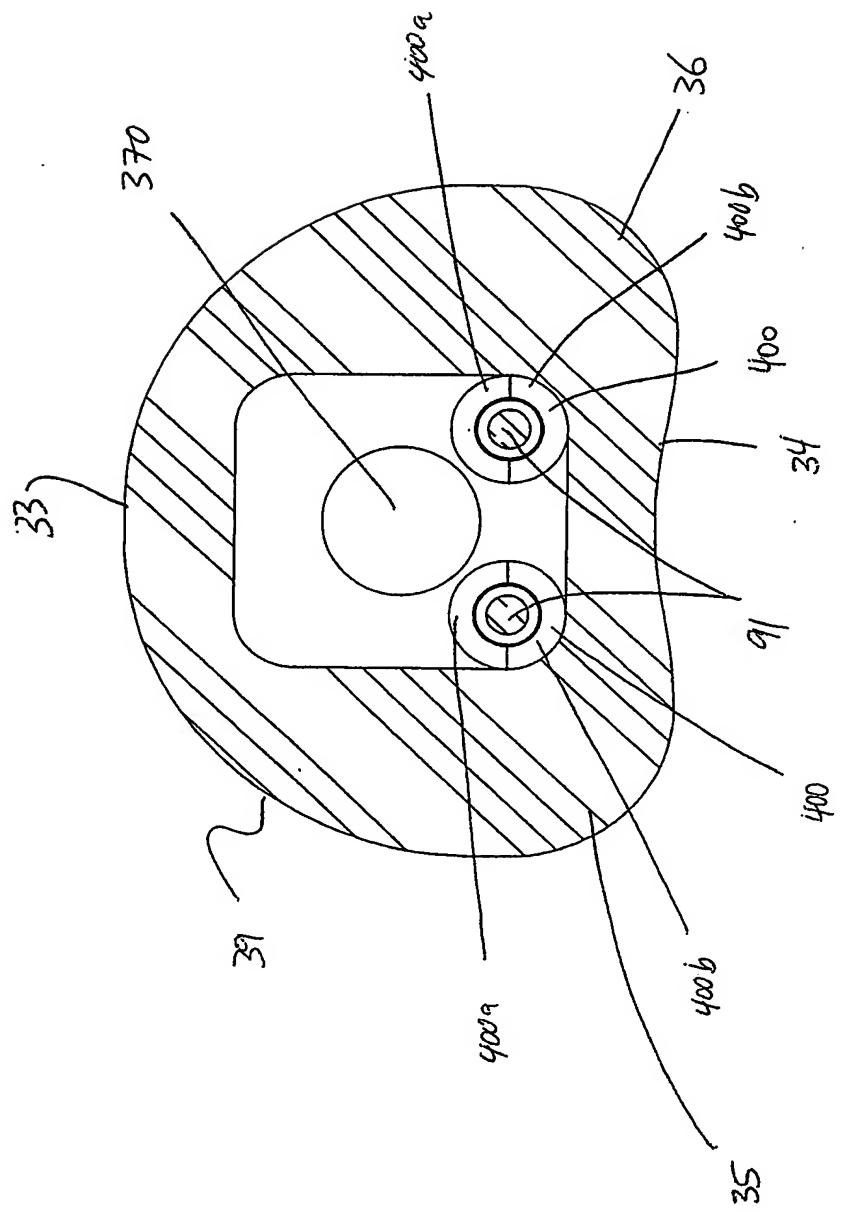

Figure 12

Figure 13

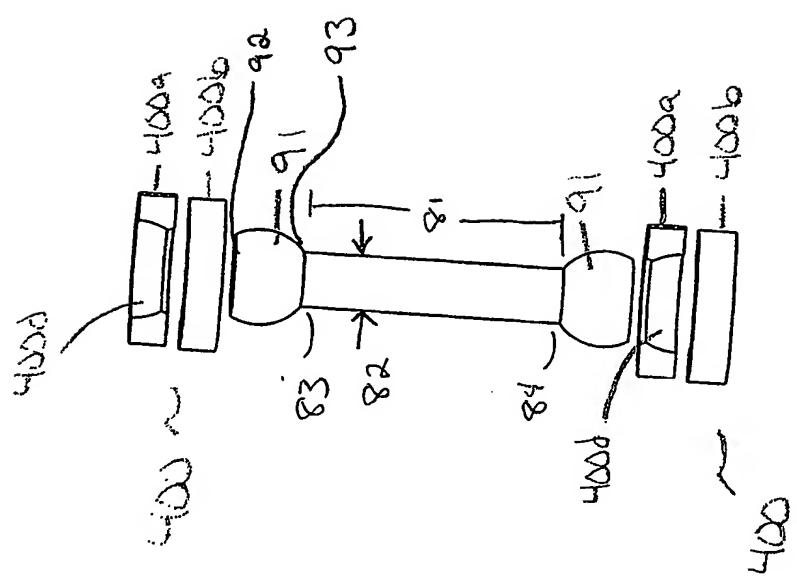

Figure 14



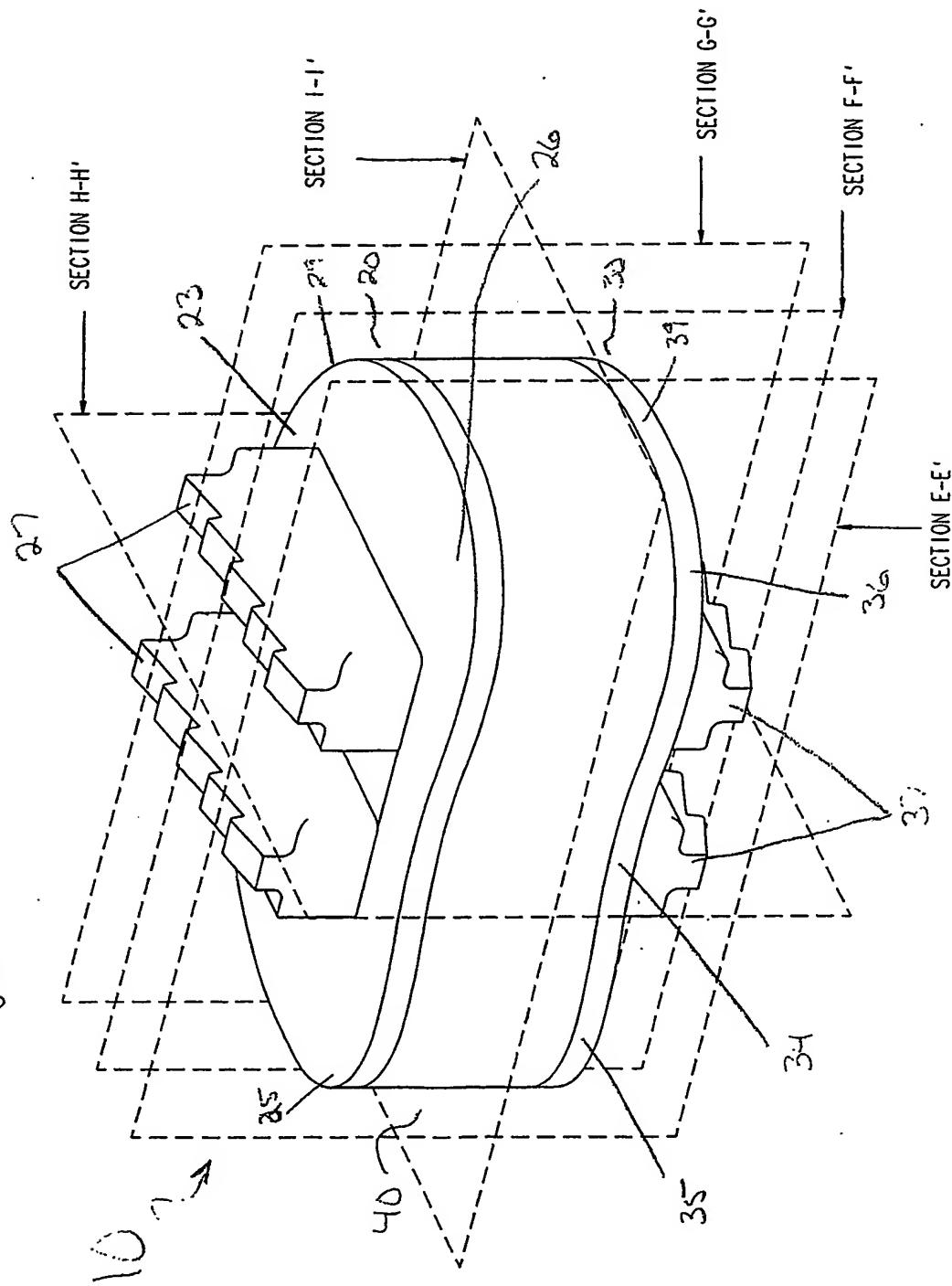

17/29



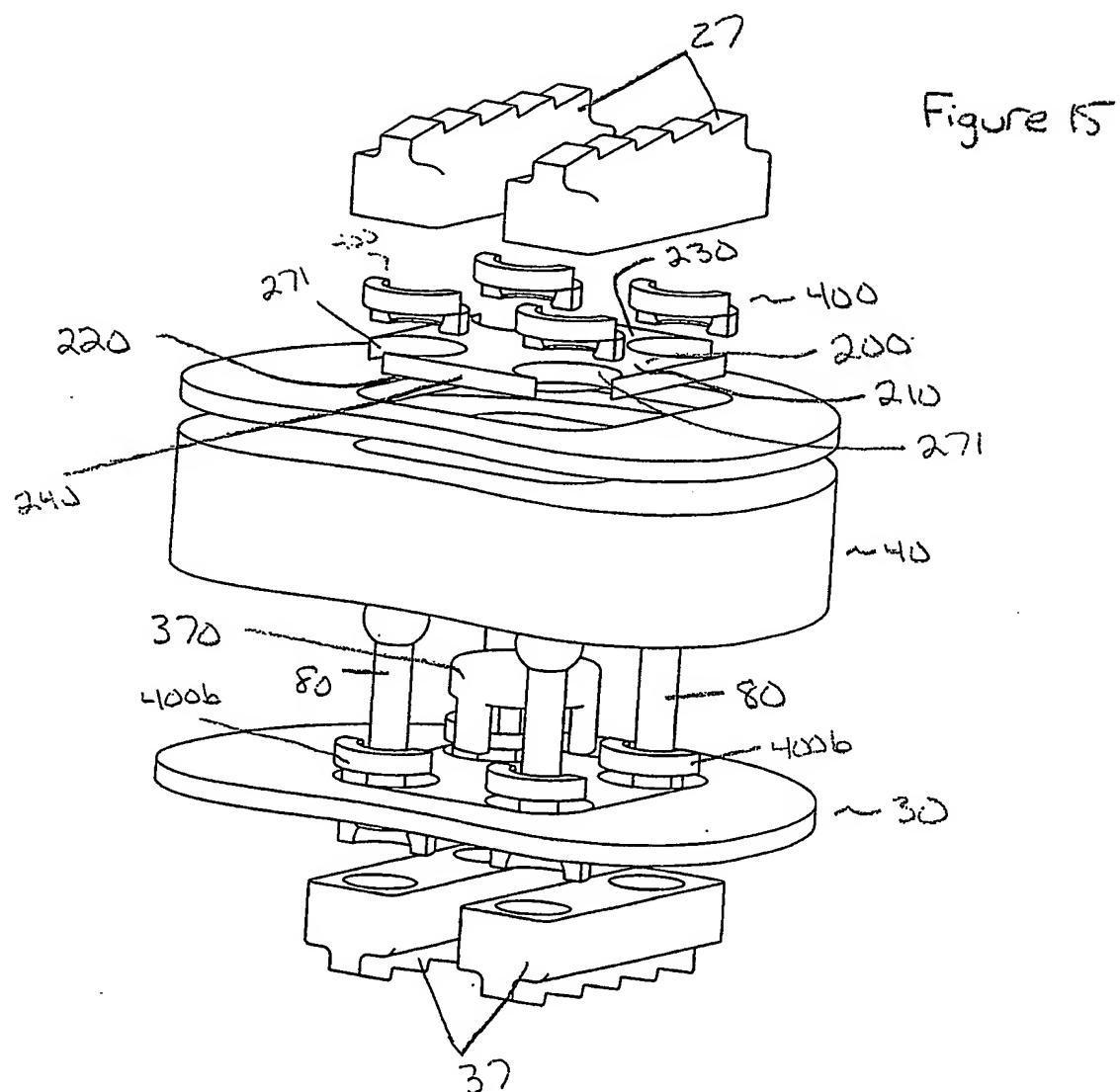

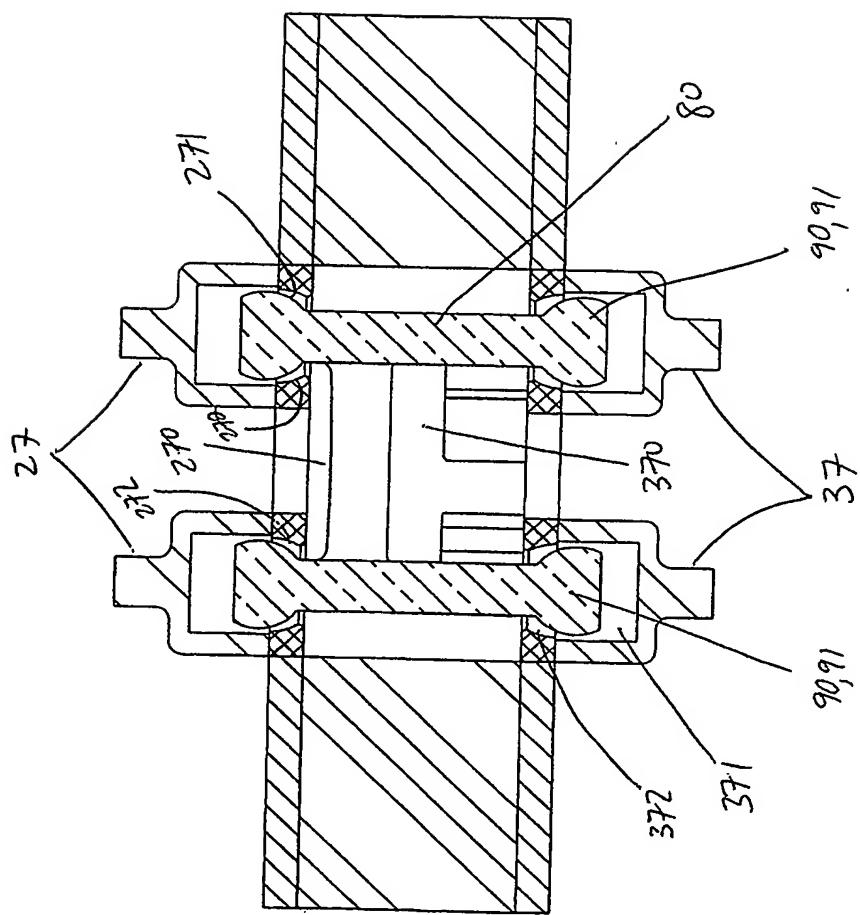

Figure 16

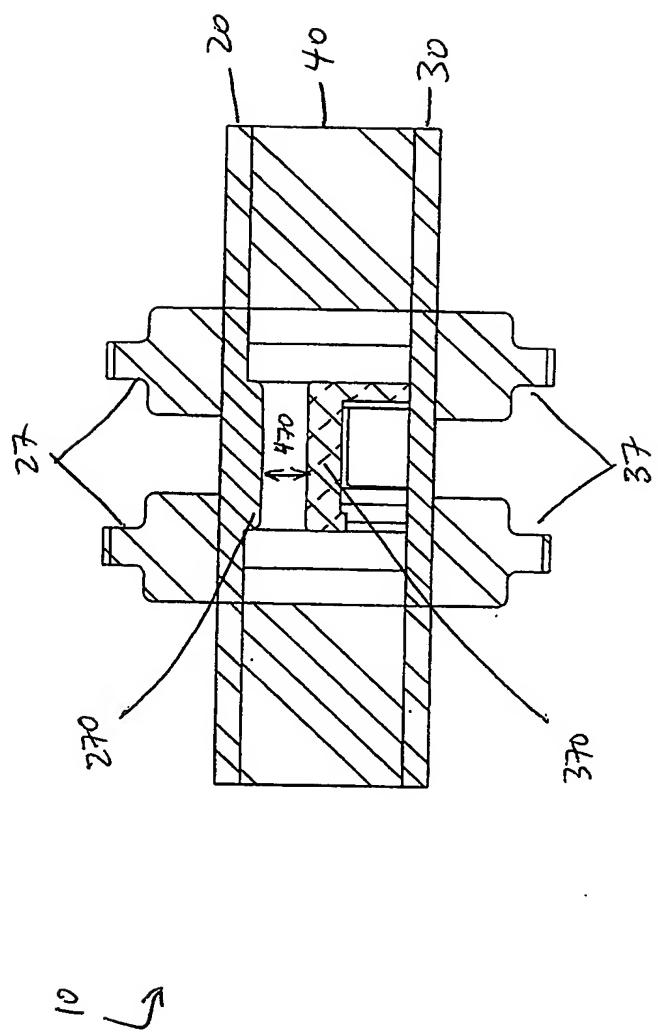

Figure 17



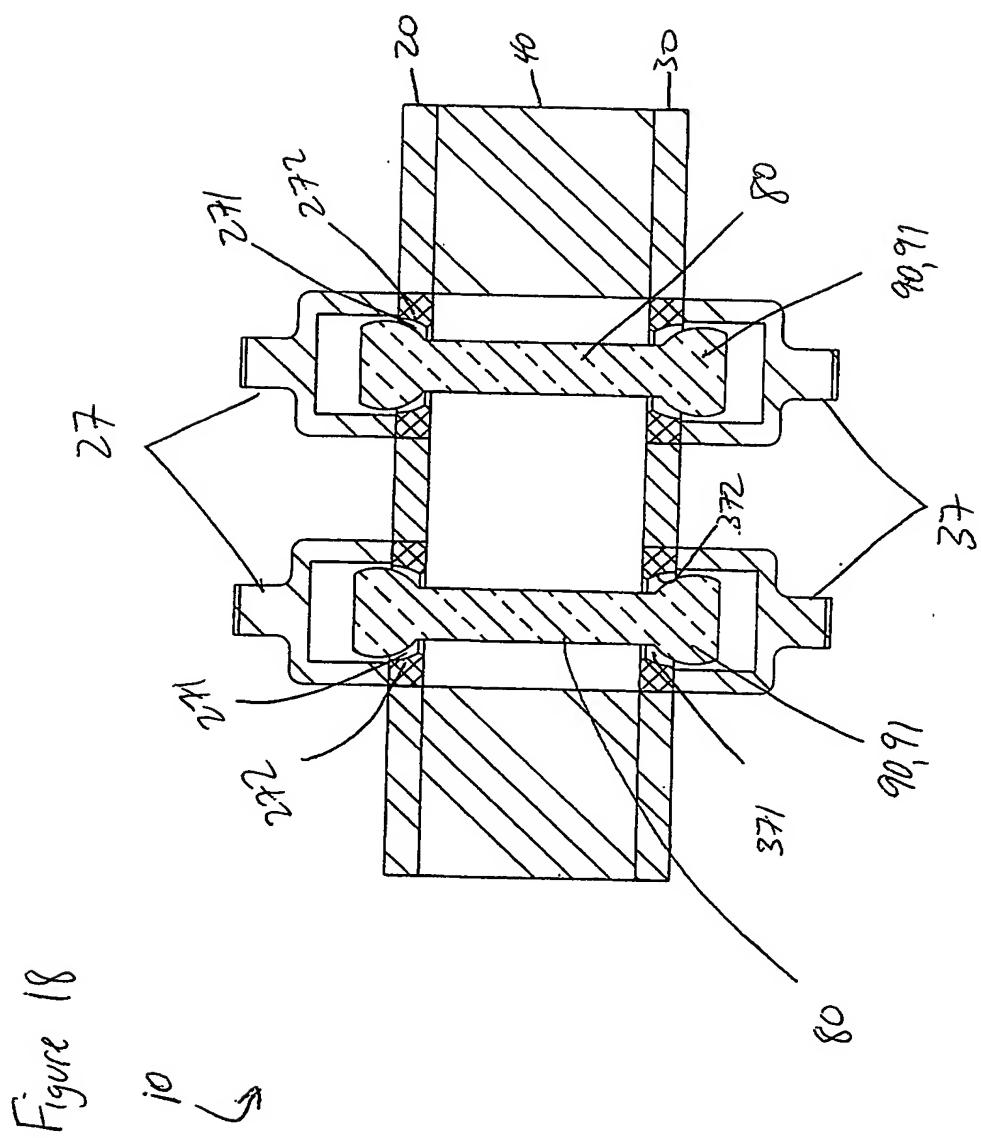

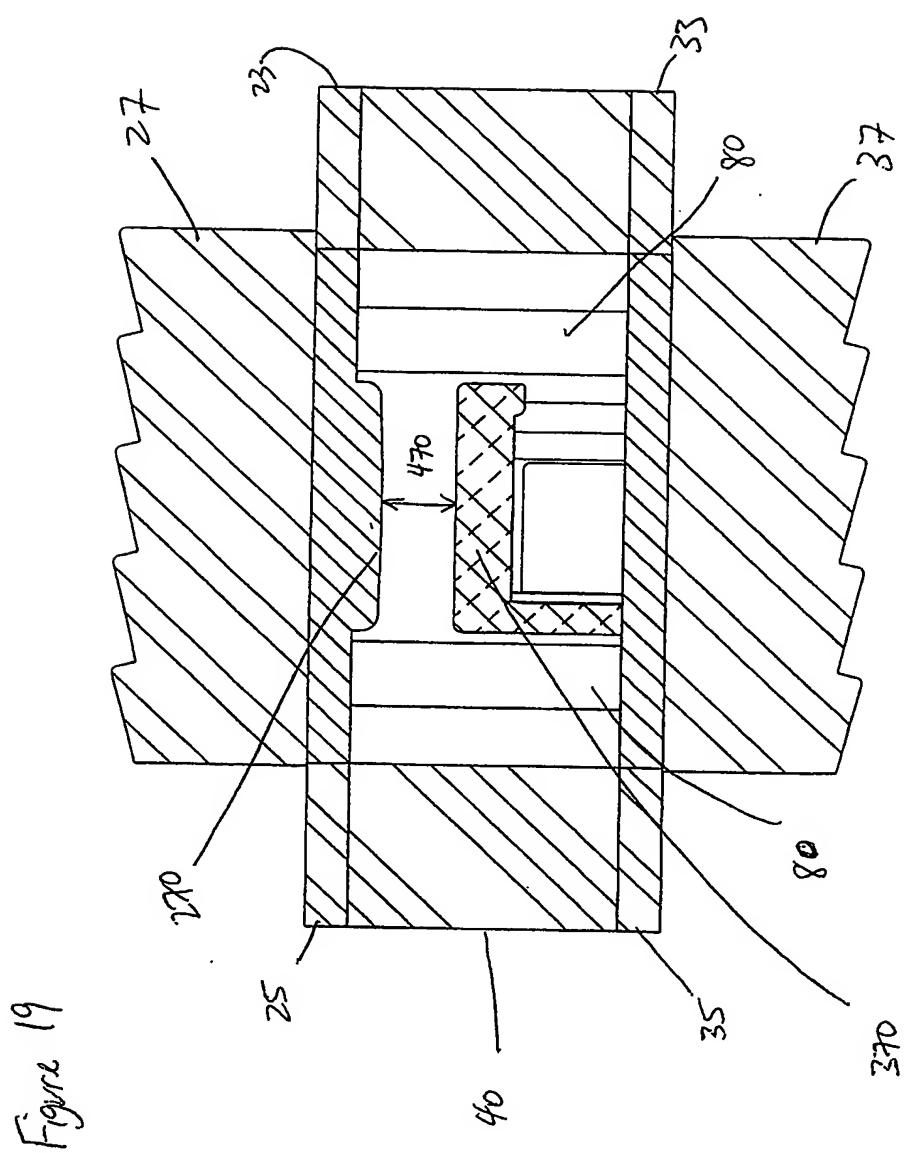

Figure 19

Figure 20





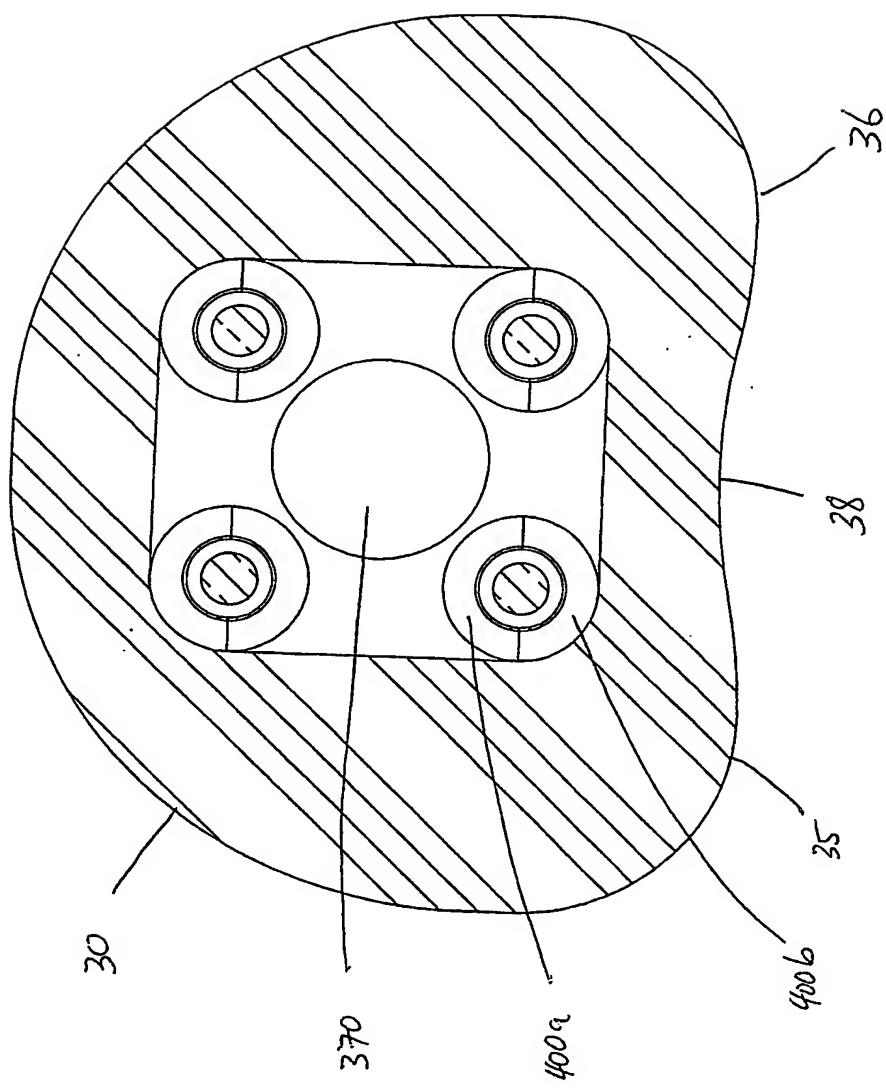

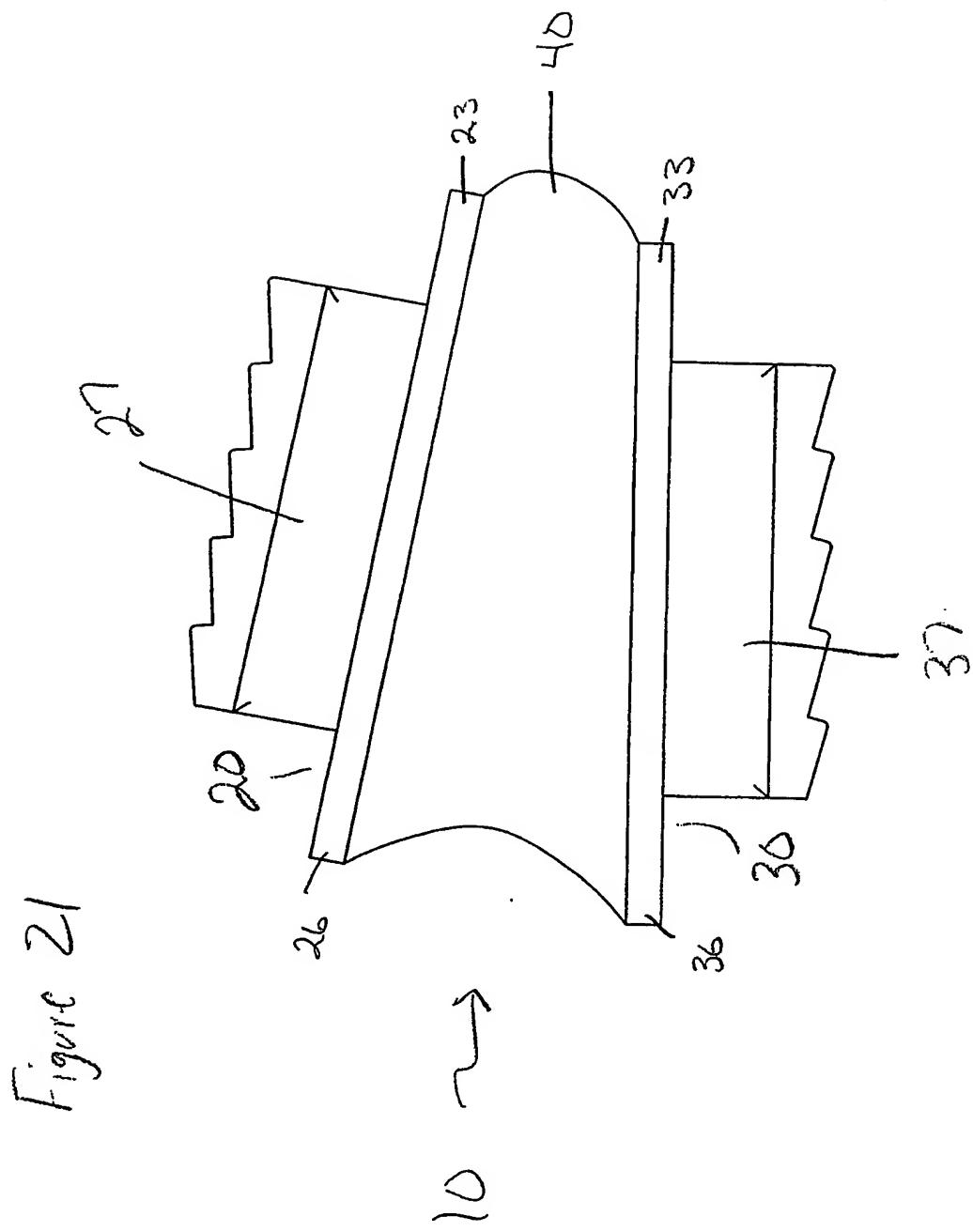

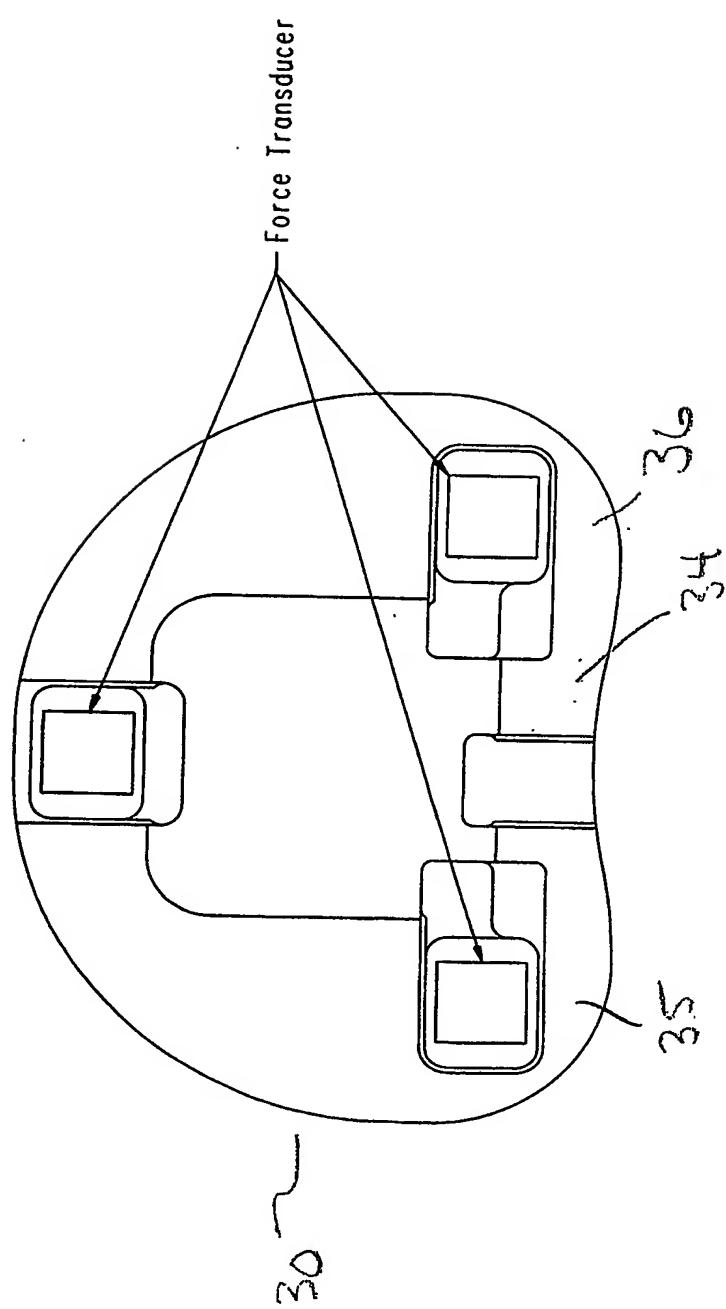

Figure 22

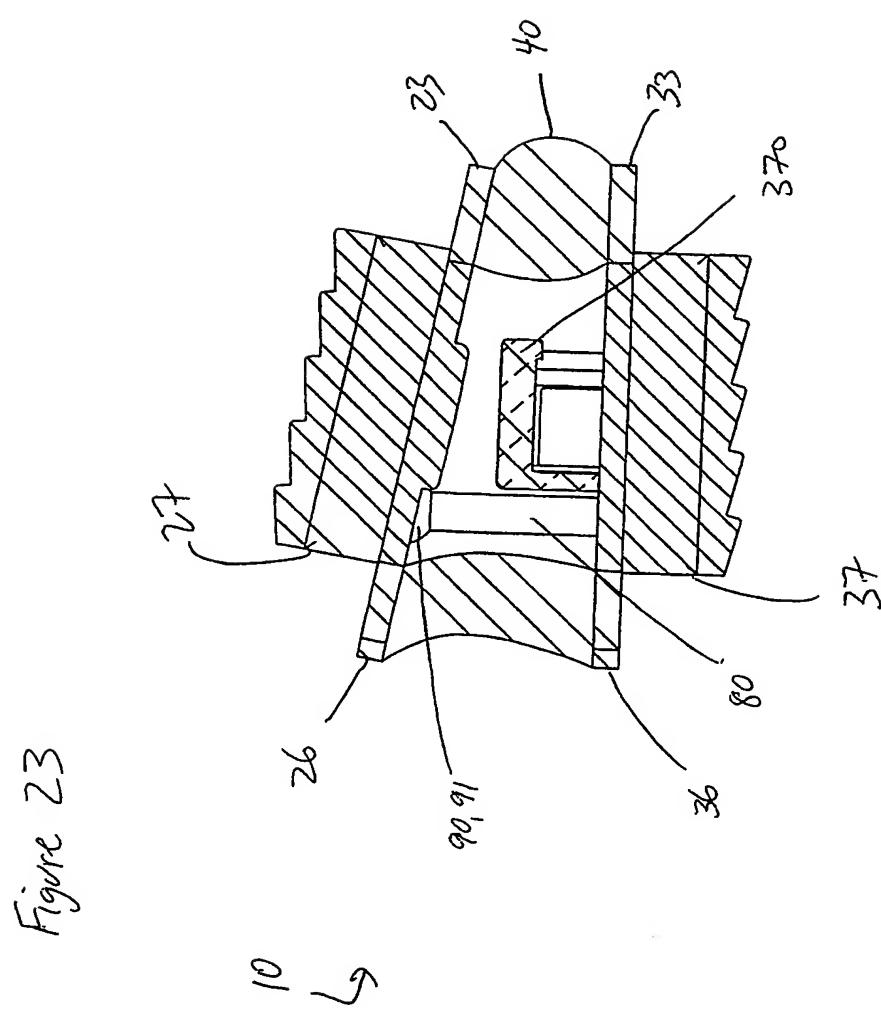

Figure 23

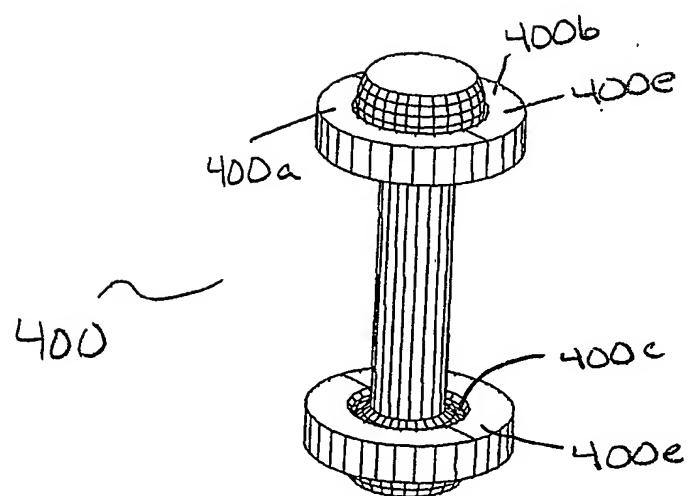

Figure 24

27/29

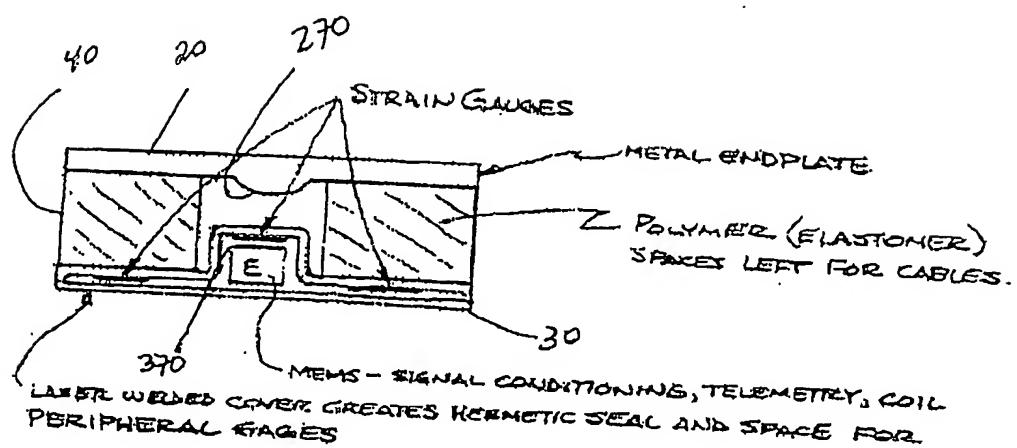

Figure 25

28/29

Figure 26

Figure 27

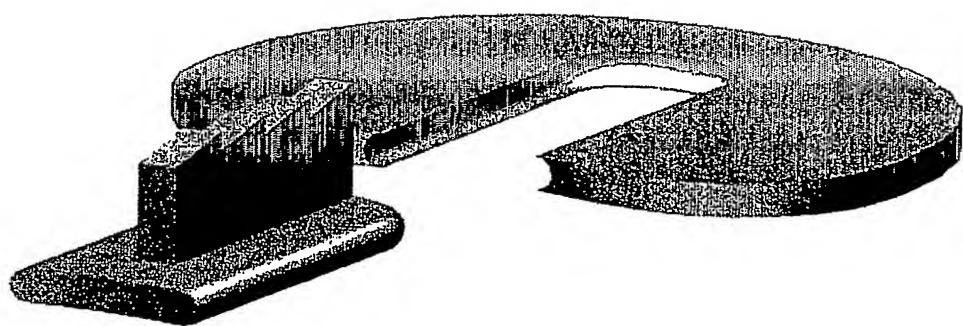

Figure 28

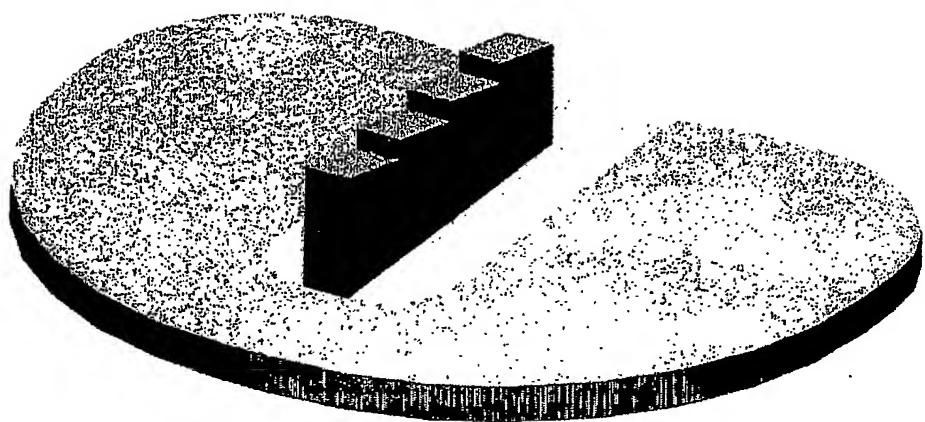

Figure 29